Case Study

Furcation restoration: 8Y Pomeranian



Dr. Andrea Poblete DVM





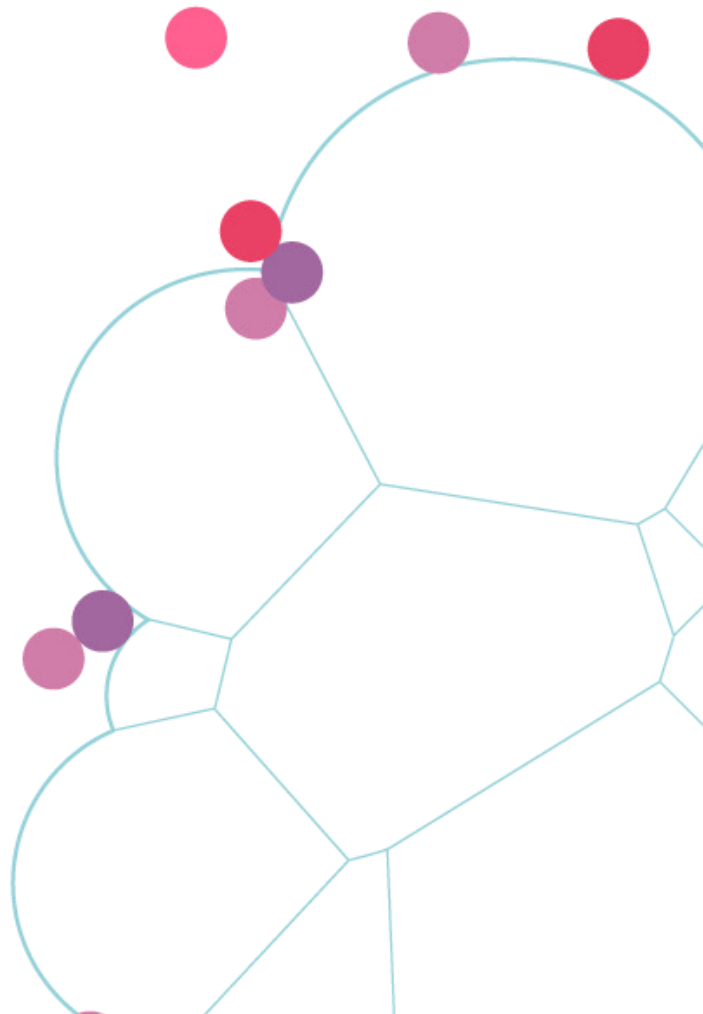

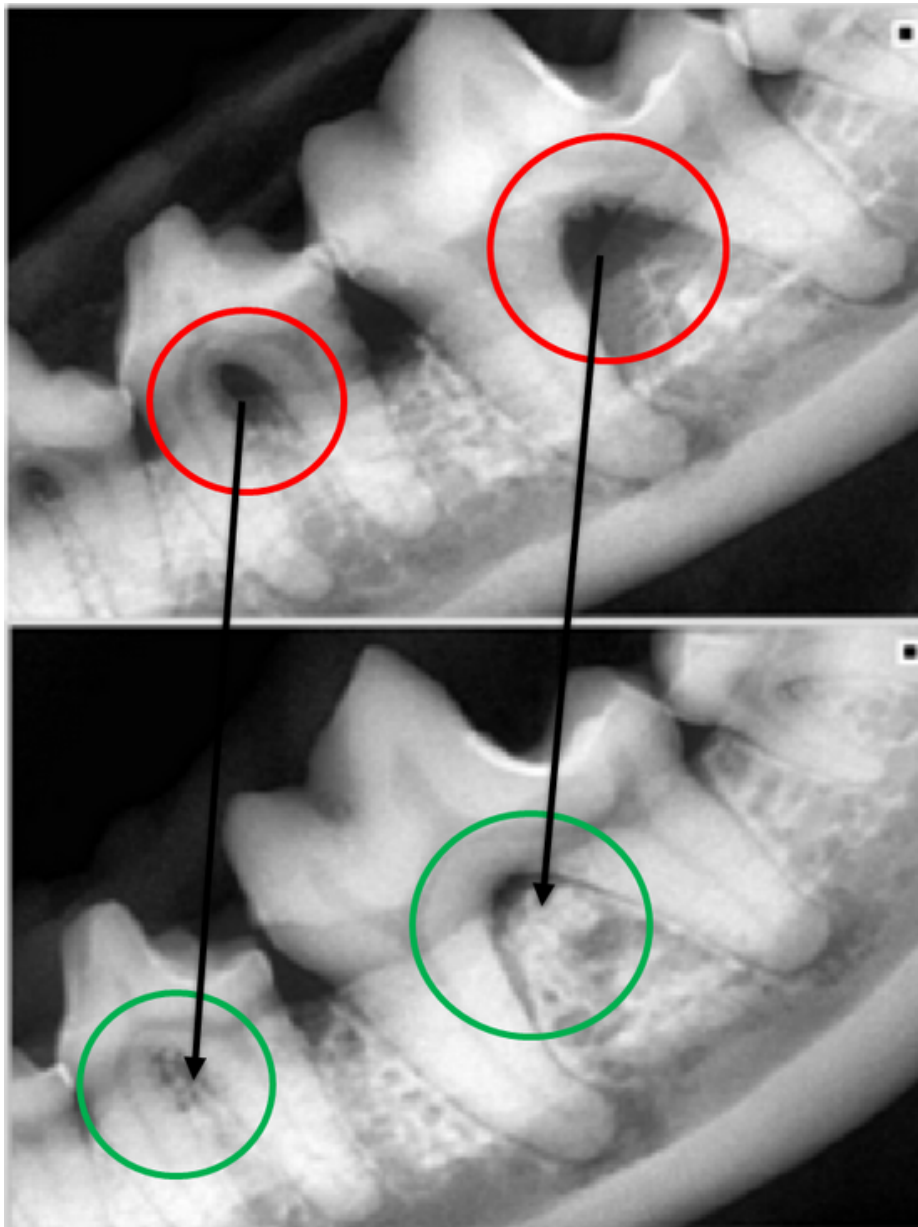

Before

After

**12 months follow up: 8Y Pomeranian DVM
Andrea Poblete**